

# HEPATITIS "B" & "C" CASE HISTORY FILE NO. - .....

Name of Patient	Age	Date
Ashok Singh	52Y	

Symptoms	Alcoholic Hepatitis
Ref. Doctor's Name	<b>V.R. Ashu Grover</b>
Diagnosis	Liver Cirrhosis & Jaundice

Positive Hepatitis "B" & "C"	Confirmed	Dated
Hepatitis	"B"	

**Treatment Started By Dated – 25-09-2012**

**VAIDHRANI – Mrs. Ashu Grover (Grow Liv D.S. Syrup Treatment)**

## **Pathological Reports (Receding Figures)**

Date	Total Serum Billirubin	Direct Serum Billirubin	S.G.O.T.	S.G.P.T.	S.ALK Phosphatase.
	Saved from <b>Liver Transplant Stage</b> & Cured by <b>Herbal Treatment</b> Only. In Reference – <b>V.R. Ashu Grover</b>				

**Negative Report Dated –**

**Full Treatment** –Grow Liv – V.K. , DS, Kabz, Evergreen

**Gratitude/Reference Letter Dated - 25-09-2012**

**PRIYAL'S GROW LIV HERBAL SYRUP**

Supporting Case Files of V.R. Ashu Grover, Bhopal

# Liver Transplant Suggested

-2-

## PRESENTING COMPLAINTS:

progressive abdominal distension & B/L leg swelling  
& reduced urine output x 2 days.

## HISTORY

Bleeding PR and soft 7-8 months.

No H/o hematemesis/melena, altered consciousness,  
fever. No other systemic symptoms.

## EXAMINATION:

Ht (cm)

BMI

BP 134/90 (mmHg)

Wt (kg)

Heart Rate 76 /min

## General Physical Examination:

Pallor ⊕, icterus ⊕ B/L Pedal edema ⊕  
No cyanosis, clubbing, LNE. Flap ⊕

## Abdomen

distension ⊕  
PF ⊕

## Chest

spleen palpable 4cm below LL costal margin  
B/L clear. BS ⊕



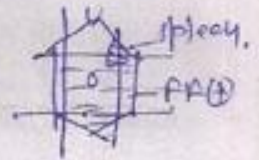

## CVS

S1S2 ⊕ Normal

## CNS

NO FND.

## COURSE AND MANAGEMENT IN THE HOSPITAL

42 year old male known alcoholic presented with above complaints.  
on evaluation diagnosed to have ALD decompensated &  
ascites, HRS & HE grade 2. he was started on  
IV antibiotics, Terlipressin, albumin, lactulose, Rifaximin  
& other supportive measure, to which patient responded.  
& his renal parameters as well as hepatic encephalopathy  
improved. Need of liver transplant. Candidacy & prognosis  
of patient explained in detail to relatives & patient.



# BIMR HOSPITALS

(Formerly Birla Institute of Medical Research)  
(Run by BIRLA NAGAR JANA SEVA TRUST)  
Surya Mandir Road, Residency, Gwalior - 474 005 (M.P.)

Ph. : 0751-2405613, 615, 617  
Fax : 0751-2405655

Patient's Name Ashak Singh Regd. No. 4559 Date of Scan 30-7-13  
Doctor's Name \_\_\_\_\_ Region WA

## ULTRASOUND REPORT

- Liver - Normal in size, shape & echotexture. No e/o IHBR dilatation and focal lesion noted.
- PV and CBD - Normal in caliber and course
- G.B. - Distended, and showing, normal wall thickness. No e/o intra-luminal stone and mass noted.
- Pancreas - Normal in size, shape and echotexture. No E/o mass lesion noted. Pancreatic duct appear normal
- Spleen - Normal in size, shape and echotexture. Splenic vein appear normal. No e/o focal lesion.
- Kidneys - Both are normal in size, shape and echotexture.  
Cortico medullary differentiation is maintained. Pelvic/ureteral system is not dilated.  
No e/o calculi and mass lesion noted.
- Urinary Bladder - Well distended. No e/o wall thickening /Calculi/Internal echoes noted.
- Prostate - Normal in size, shape and echotexture. No e/o mass lesion noted.
- No obvious paraaortic lymphadenopathy noted.  
No free fluid seen in the abdomen and pelvis.

Impression - No obvious pathology seen in the organs scanned

USG findings have technical limitation, for any disparity  
Repeated exam are required No legal liability is accepted  
Clinical Correlation is requested.

Se  
**Dr. S.K. Maheshwari**  
M.D. (Radiology)  
Reg. No. 3111  
Consultant Radiologist  
**BIMR Hospitals**  
Surya Mandir Road Gwalior  
**RADIOLOGIST**



DEPARTMENT OF GASTROENTEROLOGY  
G.B. PANT HOSPITAL

DISCHARGE SUMMARY

UNIT 1

Consultant /C

Name Ashok Singh

Age 48 yr Sex Male.

C.R. No. 232785

Gut No. 1760345

D.O.A. 6/8/12

D.O.D. 16/08/12

Address Gaytri Vihar colony, Pinter Park  
Muzar, Gwalior, MP.

Child C' CTP 11/15  
MELD - 29.0

Phone No.

Diagnosis (1) PHT - Non bleeder grade 2 Bx Vx.  
Alcoholic liver disease - ~~contraindicated~~ ~~contraindicated~~  
Decompensated with Ascites, HRS; HE - recovered

ADVISE AT DISCHARGE (2) Hemorrhoids - ~~internal~~ External

Remain in GUT OPD after 15 days

Remain GUT OPD for management  
CLAS of Hemorrhoids

Abstinence from alcohol

1. High fiber diet
- High protein diet / low fat
2. Topical ~~laser~~ ~~laser~~
3. Topical Adrenaline 100 mg 100
4. Topical zinc 100
5. Topical Bactroban 100 mg 100
6. Sitz bath 100
7. Sitz bath 100
8. Ointment ~~ointment~~ ~~ointment~~

Follow-up in GUT OPD:

Unit I: Mon/Wed/Fri 9.00 A.M.

Unit II: Tue/Thurs/Sat 9.00 A.M.

# Central Pathology Lab.

Phalka Bazar, Lashkar, Gwalior-1  
☎ 2636099, 4086135, 2426099



Dr. B.D. Goyal

M.D. (Path & Bact)

☎ 2625578, 4086136 (Res.)

e-mail : centralpathlab@yahoo.in

LAB No.	LB-0014211	Date	10/Sep/2012
Name	Ashok Singh (NH)	Sex	M
Referred By	Dr Anshuman Somani M D DM (Gastro)	Recd. No.	R-00013988

## HAEMATOLOGY ROUTINE

Test Name	Result	Units	Normal Range
HAEMOGLOBIN	8.1	gm%	(12.5-18)
TOTAL LEUKOCYTE COUNT	6800	cell/cumm	(4500-11000)
D.L.C.= POLYMORPHS	72	%	(50-70)
LYMPHOCYTES	18	%	(20-40)
EOSINOPHILS	6	%	(1-06)
MONOCYTES	4	%	(2-10)
RED BLOOD CELLS	2.61	millions	(5.0-5.5)
PLATELET COUNT	1.73	Lacks/cum m	(1.5-3.5)
P.C.V.	26.7	%	(40-54)

## BIOCHEMISTRY TEST

Test Name	Result	Units	Normal Range
BLOOD SUGAR ( R )	75.57	mg/dl	(UPTO-145)
BLOOD UREA	46.99	mg%	(10-50)
S.CREATININE	1.59	mg/dl	(0.7-1.1)
S.SODIUM	139	mmol/L	(135-155)
S.POTASSIUM	3.89	mmol/L	(3.5-5.5)

## LIVER FUNCTION TEST

Test Name	Result	Units	Normal Range
S. BILIRUBIN(Total)	1.21	mg/dl	(UPTO-1.2)
S. BILIRUBIN(Direct)	0.68	mg/dl	(UPTO-0.3)
S. BILIRUBIN(Indirect)	0.53	mg/dl	(UPTO-0.8)
S.G.O.T.	49.8	IU/L	(UPTO-40)

A

4243

SUNDAY EVENING CLOSED

Note: All tests have technical limitation. Collaborations, clinical interpretation is essential. In case of any disparity repeat examination is suggested. This report is not valid for medicolegal purpose



MR. Ashok SINGH  
AGE - 48 Y/A

Date : 11/9/12

MR. Ashok Singh, admitted under { CLD  
(Child B)  
+ Hbs }

DR. Anandamah Sonari (Gastro) dated

On. 10/9/12 to 11/9/12 for chronic

liver disease and hepato renal syndrome.

He was referred to higher center

for the further management.

  
**RE-LIFE HOSPITAL**  
OPP. Madhav Dispensary  
Gwalior (M.P.)

TREATMENT ADVISED

- Rx
- ① Cap Razo D 100
  - ② Cap Aldactone 50 100
  - ③ Tab Dypholac 18 202
  - ④ Syf Zevit 100 mg
  - ⑤ Cap Rifax 200 100
  - ⑥ Tab Cefoclax 200 7
- 18043
- X 10d

FOLLOW UP

☎ : 94256-93664  
94251-18192

**RE-LIFE HOSPITAL**

**RE-LIFE HOSPITAL**

Opp. Madhav Dispensary, Hospital Road, Gwalior (M. P.)

**डी लाइफ हॉस्पिटल**

माधव डिस्पेंसरी के सामने, हॉस्पिटल रोड, लखनऊ, ग्वालियर

**DISCHARGE TICKET**

Dr. A. Sonani

Name **Arshak Singh** Age/Sex **48/M**

S/O, D/O, W/O **Mr. Shatnagar**

Regd. No./Indoor No. **11/82/Sept/12**

Address **Pinto Park, Morar**

**CSI MP**

D/A **10/9/12** D/D **11/9/12**

Diagnosis **CID (Child B.C. was**

Condition on Discharge **Improved**

# CLINICAL SUMMARY

4/0  
 - Abnormal  
 - Unable to take  
~~Donor~~

# INVESTIGATIONS

Hb - 8.1  
 WBC - 6800  
 PLT - 1.23  
 RBS - 75.57  
 Urea - 46.99  
 S. Creati - 1.59  
 NGT - 130  
 K<sup>+</sup> - 3.89  
 S. Potassium - 1.21  
 SGOT - 0.53

# TREATMENT GIVEN

W Antacid  
 IV Antibiotic  
 1st  
 Supportive



# NAIK

S P I R A L  
CT SCAN AND  
DIAGNOSTIC  
C E N T R E



**Dr. Anil Naik**

MBBS, DMRE  
Consultant Radiologist & Sonologist  
Reg. No.: 8966

Near Nerbada Sweets, 11 Royal Market, Bhopal Ph.: 0755-2544332, Mob.: 9826054433

**ASHOK SINGH 50Y/M**  
**DR ASHU GROVER**  
**USG ABDOMEN**

**13/10/2012**

**LIVER:** IS MILDLY SMALL SIZED IN MIDHEPATIC LINE . PARENCHYMA HAS MILDLY HETEROGENOUS ECHOGENICITY AND CONTOURES ARE SLIGHTLY IRREGULAR . NO MASS SEEN . PORTAL VEIN NORMAL . BILIARY CHANNELS SEEN UNDISTENDED .

**GALL BLADDER:** IS SEEN NORMAL IN SIZE AND WALLS ARE NORMALLY THICK. NO CALCULUS SEEN IN THE LUMEN . CBD IS NORMAL.

**KIDNEYS:** NORMAL IN SIZE, SHAPE & LOCATION . PELVICALYCEAL SYSTEM AND CORTICOMEDULLARY DEFINITION ARE NORMAL NO CALCULUS SEEN IN BOTH KIDNEYS .

**PANCREAS:** NORMAL IN SIZE, SHAPE AND ECHOPATTERN.

**SPLEEN:** MILDLY ENLARGED, PARENCHYMA NORMAL.

**RETROPERITONEUM:** NORMAL . NO ADENOPATHY SEEN.

**URINARY BLADDER:** IS NORMALLY FILLED. NO CALCULUS SEEN .

**PROSTATE:** NORMAL. PARENCHYMA HOMOGENOUS .

**SMALL FREE FLUID SEEN IN INFRAUMBILICAL REGION .**

**INFERENCE: USG ABDOMEN**

ABOVE MENTIONED CHANGES IN LIVER ARE SUGGESTIVE OF LIVER PARENCHYMAL DISEASE ( LIVER CIRRHOSIS ) WITH MILD SPLENOMEGALY WITH SMALL ASCITES .

PLEASE CORRELATE./

THANKS FOR REFERENCE.

**DR ANIL NAIK**

**SONOLOGIST**





# BIMR HOSPITALS

(Formerly Birla Institute of Medical Research)  
(Run by BIRLA NAGAR JANA SEVA TRUST)  
Surya Mandir Road, Residency, Gwalior - 474 005 (M.P.)

Ph. : 0751-2405613, 615, 617  
Fax : 0751-2405655

Patient's Name Ashak Singh Regd. No. 6105 Date of Scan 16.11.12  
Doctor's Name \_\_\_\_\_ Region W.D.

## ULTRASOUND REPORT

Small Contracted Liver - Size of Liver - 10 cm. Echotexture changed.  
Liver - Normal in size, shape & echotexture. No e/o IHBR dilatation and focal lesion noted.

P.V. dilated Size of P.V. - 13 cm.  
PV and CBD - Normal in caliber and course

G.B. - Distended, and showing, normal wall thickness. No e/o intra-luminal stone and mass noted.  
Wall thickened

Pancreas - Normal in size, shape and echotexture. No E/o mass lesion noted. Pancreatic duct appear normal

Small enlarged in size. Size of Spleen - 13 cm  
Spleen - Normal in size, shape and echotexture. Splenic vein appear normal. No e/o focal lesion.

Kidneys - Both are normal in size, shape and echotexture.  
Cortico medullary differentiation is maintained. Pelvicallyceal system is not dilated.  
No e/o calculi and mass lesion noted.

Urinary Bladder - Well distended. No e/o wall thickening/Calculi/internal echoes noted.

Prostate - Normal in size, shape and echotexture. No e/o mass lesion noted.

\* No obvious paraaortic lymphadenopathy noted.

\* No free fluid seen in the abdomen and pelvis.

Moderate amount of fluid seen in abdomen & pelvis.

Impression - Cirrhosis of Liver  
Mild Splenomegaly  
Moderate amount of Ascites.

USG findings have technical limitation, for any disparity  
Repeated exam are required No legal liability is accepted  
Clinical Correlation is requested.

Portal Hypertension

Dr. S.K. Maheshwari  
M.D. (Radiology)  
Reg. No. 3451  
Consultant Radiologist  
BIMR Hospitals  
Surya Mandir Road Gwalior

RADIOLOGIST



## Transplant Package from ILBS Delhi



**INSTITUTE OF LIVER & BILIARY SCIENCES**  
(An Autonomous Society under Government of NCT of Delhi)  
D-1, Vasant Kunj, New Delhi, India  
Phone No: 46300000, 64703891, 26123504  
Email: [info@ilbs.in](mailto:info@ilbs.in), Website: <http://www.ilbs.in>

### LIVER TRANSPLANT PACKAGE

**Cost of the package- 1,150,000 (Rupees Eleven Lakhs Fifty Thousand)**

The package includes


1. 30 day stay for the recipient and 15 days for the donor starting one day prior to the transplant surgery
2. Charges for Medical and surgical consumables, surgical and procedure charges, Theatre charges, Anaesthesia charges, Pharmacy investigations and in house doctor consultation

The package excludes

1. Charges for Immunosuppressant drugs like Basiliximab/Daclizumab, HBIG, and Peg Interferon
2. Cross Matching Charges for Blood and Blood Products
3. Pre-Transplant evaluation of Donor and Recipient
4. Liver Dialysis – An approximate expenditure will be Rs 200,000 (2 Lakh Rupees) per episode of liver dialysis
5. Consultation charges by the empanelled doctor
6. Post Transplant there is a lifelong requirement of medication and investigations. In the first year the expenses shall be @ 30,000 (Thirty thousand Rupees) per month

Kindly Note:

All Charges are extra if the stay is beyond the above mentioned package and will be billed at per diem charges according to room category. The cost exclusive of the package for Sl. 1, 2, 3 and 5 may amount to approximately Rs. 250,000 (Two Lakh Fifty Thousand Rupees).

  
Authorized Signatory



## MEDANTA INSTITUTE OF LIVER TRANSPLANT AND REGENERATIVE MEDICINE

MEDANTA- THE MEDCITY, Sector 38, Gurgaon, Haryana. Telephone Nos+91 124 4141414, 4834777.

Dr AS Soin MS, FRCS (Gen Surg), FRCS (Transplant Surg.), Cambridge, UK

Padma Shri

Liver Transplant and Hepatobiliary Surgeon

Chairman, Medanta Institute of Liver Transplantation and Regenerative Medicine

### Standard Liver Transplant Package

#### 1. Pre Transplant charges

for both patient & donor *Opd basis*

(a. Evaluation Charges (Liver tx team and Hepatology)\*

b. Investigations and Clearances of patient and one donor

Rs.2,00,000/-

Rs.75,000/-

Rs.1,25,000/-

#### 2. Hospital Transplant Package

(Recipient ICU 5days & total stay 20days;

donor ICU 2days and total stay 8days )

Single Room ICU Single Room

2 5 13

1 2 5

Total

20 Days

8 Days

Rs. 1,25,000/-

#### 3. Post Liver Transplant charges

for both patient & donor

To be paid at first follow up patients and donor

Life time consultation charges for Hepatology and Liver transplant team -----

Total Rs. 23,50,000/-

Note : Patient needs to spend pre and post transplant expenses intermittently (Item 1&3), so it is recommended to carry this amount in cash. In-patient Liver Transplant package (item 2) can be transferred directly to hospital account /DD can be issued in the name of Global Health Pvt Ltd

Note : Cost of Hepatitis B Immunoglobulin Rs 5,00,000/- which will be extra other than package( Immunoglobulins of OT day till D14)

HLA charges will be extra. ( Blood Requirement: 18 Random Blood, 5 same blood group for platelets one day before surgery.)

P.P. - 14,000/-



Dr. A. S. Soin

Chief Liver Transplant and Hepatobiliary Surgeon

Chairman, Medanta Institute of Liver Transplantation

and Regenerative Medicine

Coordinators: +91-9717772222(Geeta), +91-8800276222 (Silji)

Appointments: +91-8800267222(Jitender), +91-9999282222(Yogesh)

Duty Doctor no:s: +91-9650004527, +91-965004526

\*Once evaluation is done, this charge is not refundable.

# DIAGNOSTIC REPORT



CLIENT CODE : C000032339

## CLIENT'S NAME AND ADDRESS :

SRL LAB - WALK-IN  
6, HALVIYA NAGAR, OPP. AIRTEL, FIRST FLOOR,  
JANAK VIHAR COMPLEX,  
BHOPAL 462003  
MADHYA PRADESH INDIA  
755-4412121

SUPER RELIGARE LABORATORIES LTD.  
FIRST FLOOR, JANAK VIHAR COMPLEX,  
6 MALVIYA NAGAR, OPP. AIRTEL OFFICE  
BHOPAL, 462003  
MADHYA PRADESH, INDIA  
Tel : 0755 - 441 2121, Fax : 0755-4057333

## REFERRING DOCTOR

DR. Ashu Grover

## DRAWN

25/09/2012 11:35

## RECEIVED

25/09/2012 12:10

## REPORTED

25/09/2012 14:03

## PATIENT NAME

ASHOK SINGH

## CLIENT PATIENT ID :

## ACCESSION NO.

0025LI003036

## AGE

52 Years

## SEX

Male

## DATE OF BIRTH

## PATIENT ID

ASHOM25098025

## CLINICAL INFORMATION

## TEST REPORT STATUS

Final

## IN RANGE

## RESULTS

## OUT OF RANGE

## Pathological

## Reference Range

## UNITS

## HAEMATOLOGY

### HEMOGLOBIN & HEMATOCRIT, EDTA WHOLE BLOOD

#### HEMOGLOBIN

L 7.6

13 - 17

g/dL

#### HEMATOCRIT

L 22.9

40.0 - 50.0

%

#### Test Method(s)

Hb HEMO-CRIT & HEMATOCRIT, EDTA WHOLE BLOOD Spectrophotometric/Reaction - Spectrophotometer Calculation

Dr. Ankana Singh Thakur  
Pathologist



# REPORT



PATIENT CODE : C000032339

## CLIENT'S NAME AND ADDRESS :

SRL LAB - WALK-IN  
6, MALVIYA NAGAR, OPP. AIRTEL, FIRST FLOOR,  
JANAK VIHAR COMPLEX,  
BHOPAL 462003  
MADHYA PRADESH INDIA  
755-4412121

SUPER RELIGARE LABORATORIES LTD,  
FIRST FLOOR, JANAK VIHAR COMPLEX,  
6 MALVIYA NAGAR, OPP. AIRTEL OFFICE  
BHOPAL, 462003  
MADHYA PRADESH, INDIA  
Tel : 0755 - 441 2121, Fax : 0755-4057333

## REFERRING DOCTOR

DR. Ashu Grover

## DRAWN

25/09/2012 11:35

## RECEIVED

25/09/2012 12:10

## REPORTED

25/09/2012 14:03

## PATIENT NAME

ASHOK SINGH

## CLIENT PATIENT ID :

## ACCESSION NO.

D025L1003036

## AGE

52 Years

## SEX

Male

## DATE OF BIRTH

## PATIENT ID

ASHOM25090025

## CLINICAL INFORMATION

TEST REPORT STATUS	Final	IN RANGE	RESULTS OUT OF RANGE	Biological Reference Range	UNITS
<b>BIO CHEMISTRY</b>					
<b>LIVER FUNCTION TEST (WITHOUT GGT)</b>					
ASPARTATE AMINOTRANSFERASE, SERUM					
ASPARTATE AMINOTRANSFERASE (AST/SGOT)		H 40		15 - 37	U/L
ALANINE AMINOTRANSFERASE, SERUM					
ALANINE AMINOTRANSFERASE (ALT/SGPT)	31			30 - 65	U/L
ALKALINE PHOSPHATASE, SERUM					
ALKALINE PHOSPHATASE		H 265		50 - 136	U/L
LACTATE DEHYDROGENASE, SERUM					
LACTATE DEHYDROGENASE	173			100 - 190	U/L
BILIRUBIN (TOTAL, DIRECT, INDIRECT), SERUM					
BILIRUBIN, TOTAL	* 0.98			0.00 - 1.00	mg/dL
BILIRUBIN, DIRECT	0.28			0.00 - 0.30	mg/dL
BILIRUBIN, INDIRECT	0.7			0.1 - 1.0	mg/dL
TOTAL PROTEIN, ALBUMIN, GLOBULIN, SERUM					
TOTAL PROTEIN	7.6			6.4 - 8.2	g/dL
ALBUMIN		L 2.7		3.4 - 5.0	g/dL
GLOBULIN		H 4.9		2.0 - 4.1	g/dL
ALBUMIN/GLOBULIN RATIO		L 0.6		1.0 - 2.1	Ratio

### Test Method(s)

ASPARTATE AMINOTRANSFERASE, SERUM: Spectrophotometry, UV with Pyridoxal-5-Phosphate  
ALANINE AMINOTRANSFERASE, SERUM: Spectrophotometry, UV with Pyridoxal-5-Phosphate  
ALKALINE PHOSPHATASE, SERUM: Spectrophotometry, p-nitro-AMP buffer  
LACTATE DEHYDROGENASE, SERUM: Spectrophotometry, Modified Enzymatic method - Pyruvate  
BILIRUBIN (TOTAL, DIRECT, INDIRECT), SERUM: Spectrophotometry  
TOTAL PROTEIN, ALBUMIN, GLOBULIN, SERUM: Spectrophotometry, Buret, BCP, End Point / Calculated

**\*\*End Of Report\*\***

Please visit [www.srlworld.com](http://www.srlworld.com) for related Test Information for this accession



# REPORT



CLIENT CODE : C000032339

## CLIENT'S NAME AND ADDRESS :

SRL LAB - WALK-IN  
6, MALVIYA NAGAR, OPP. AIRTEL, FIRST FLOOR,  
JANAK VIHAR COMPLEX,  
BHOPAL 462003  
MADHYA PRADESH INDIA  
755-4412121

SUPER RELIGARE LABORATORIES LTD.  
FIRST FLOOR, JANAK VIHAR COMPLEX,  
6 MALVIYA NAGAR, OPP. AIRTEL OFFICE  
BHOPAL, 462003  
MADHYA PRADESH, INDIA  
Tel : 0755 - 441 2121, Fax : 0755-4057333

## REFERRING DOCTOR

DR. Ashu Grover

## DRAWN

25/09/2012 11:35

## RECEIVED

25/09/2012 12:10

## REPORTED

25/09/2012 14:03

## PATIENT NAME

ASHOK SINGH

## CLIENT PATIENT ID :

## ADMISSION NO.

0025L1003036

## AGE

52 Years

## SEX

Male

## DATE OF BIRTH

## PATIENT ID

ASHOK25096025

## CLINICAL INFORMATION

## TEST REPORT STATUS

Final

## IN RANGE

## RESULTS

## OUT OF RANGE

## Biological

## Reference Range

## UNITS

Dr. Ankana Singh Thakur  
Pathologist

Printed on good quality paper. An impression of SRL's supports for the environment.

India's Leading Diagnostics Network

Page 3 Of 3

All investigations have their limitations which are imposed by the limits of sensitivity and specificity of individual assay procedures as well as the specimen received by the laboratory. Isolated laboratory investigations never confirm the final diagnosis of the disease. They only help in arriving at a diagnosis in conjunction with clinical presentation and other related investigations. (Also refer to "CONDITIONS OF REPORTING" on the reverse.)

PARTIAL REPRODUCTION OF THIS REPORT IS NOT PERMITTED

BIRLA INST MEDICAL RES CENTRE  
17/01/38 GC -  
15:23:47  
C36 3.5



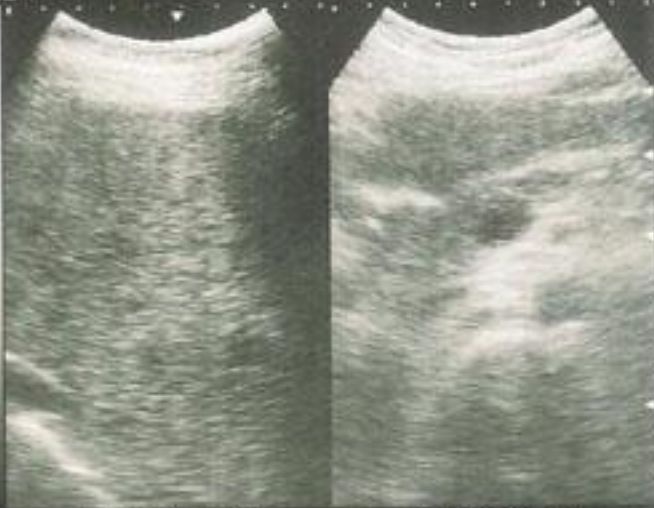

065 DR66 D150

065 DR66 D150

BIRLA INST MEDICAL RES CENTRE  
17/01/38 GC -  
15:24:18  
C36 3.5



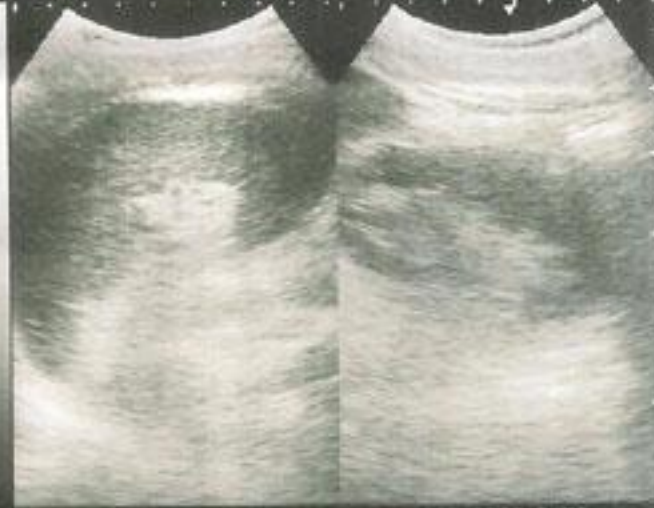

065 DR66 D150

065 DR66 D150

BIRLA INST MEDICAL RES CENTRE  
17/01/38 GC -  
15:23:38  
C36 3.5



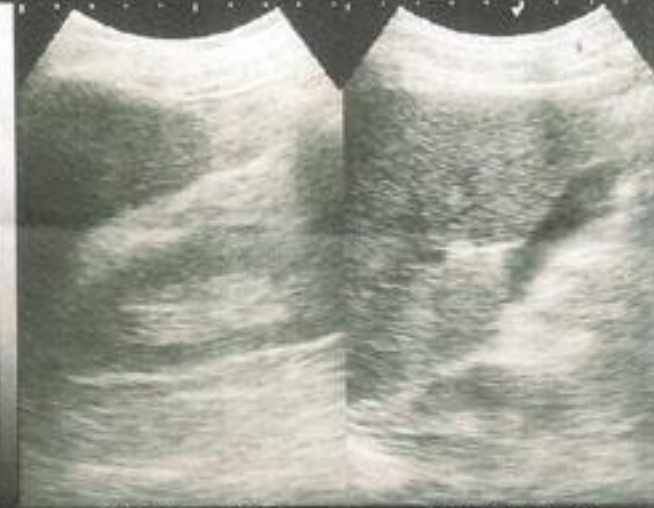

065 DR66 D150

065 DR66 D150

SPI

Medica  
ANA  
Gwallo

.....Re

ND R

vo IHE

all thic

re. No

Spleni

otextur

tainex

Calcul

No e/c



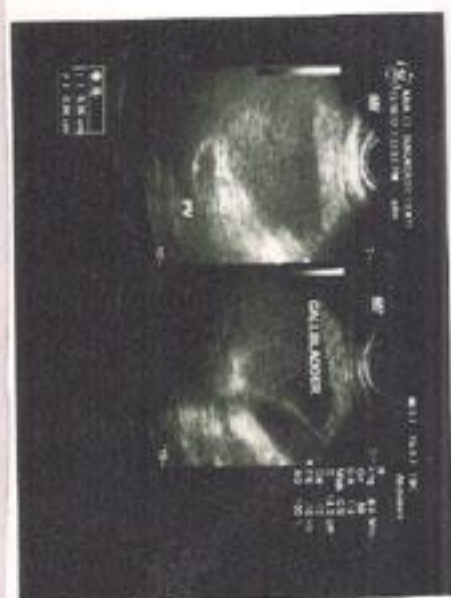

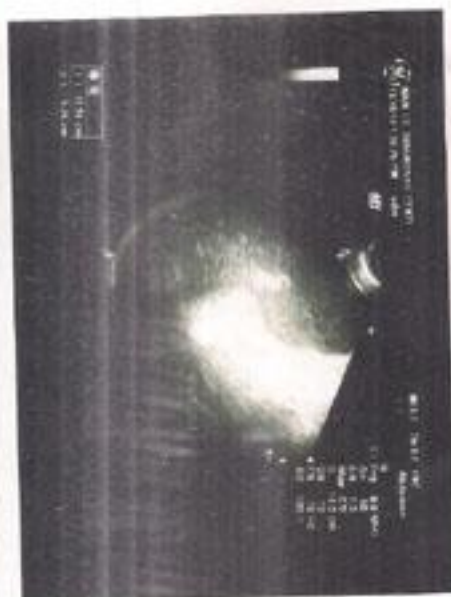

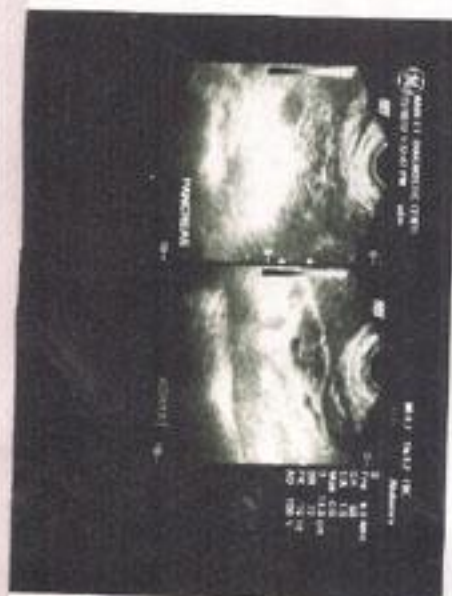

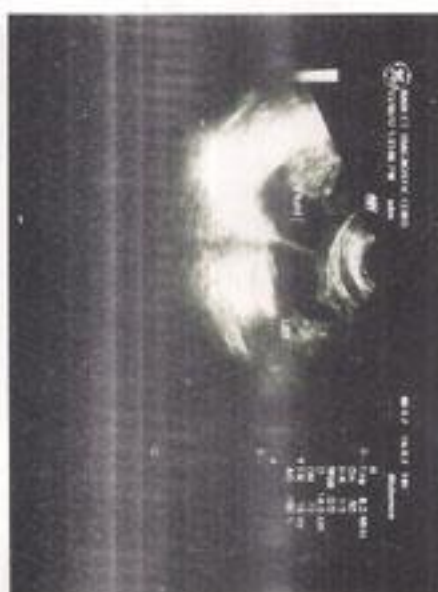

Aslak





